ROYAL LONDON
OPHTHALMIC HOSPITAL,

The Royal London Ophthalmic Hospital Reports.

1906.

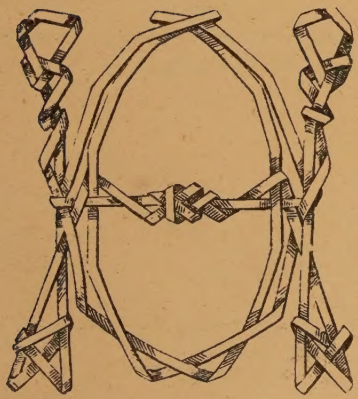

VOLUME SIXTEEN.

LONDON:

J. & A. CHURCHILL, 7, GREAT MARLBOROUGH STREET.

LONDON:
HARRISON AND SONS, PRINTERS IN ORDINARY TO HIS MAJESTY,
ST. MARTIN'S LANE.

CONTENTS

OF

THE SIXTEENTH VOLUME.

PART I.

PAGE

1. E. NETTLESHIP, I. On Renal Retinitis in Young Subjects and on the Relative Frequency of Juvenile Interstitial Nephritis in the Two Sexes 1
2. II. Observations on the Prognostic and Diagnostic Value of Retinitis in Diabetes 11
3. E. TREACHER COLLINS, Primary Chancre of the Conjunctiva and Interstitial Keratitis 16
4. J. HERBERT PARSONS, Curator, The Innervation of the Pupil 20
5. GEORGE COATS, F.R.C.S., Thrombosis of the Central Vein of the Retina 62

PART II.

6. E. TREACHER COLLINS, On the Development of the Accommodative Power of the Human Lens (Illustrated)..... 123
7. H. HERBERT, Two Cases of Colloid (Hyalin) Degeneration of Tarsus and Conjunctiva (Illustrated)..... 135
8. J. HERBERT PARSONS, A Case of Glioma Retinæ in a Shrunken Globe 141
9. W. ILBERT HANCOCK, A Case of (?) Tubercle of the Retina (Illustrated) 150
10. M. S. MAYOU, Intradural Tumour of the Optic Nerve. Neuro-fibromatosis (Illustrated)..... 155
11. GEORGE COATS, The Structure of the Membrane of Bruch, and its Relation to the Formation of Colloid Excrescences (Illustrated).. 164

PART III.

12. E. NETTLESHIP, On Heredity in the Various Forms of Cataract 179
13. E. TREACHER COLLINS, Capsular Complications after Cataract Extraction (Illustrated) 247

PAGE

14. George Coats (Curator), Obstruction of the Central Artery of the Retina (Illustrated) 262

15. Angus Macnab, M.B., F.R.C.S., Marginal Blepharitis: its Cause, Pathology, and Treatment 307

16. M. S. Mayou, On Implantation Dermoids of the Conjunctiva (Illustrated) 318

17. S. A. Owen, Glioma Retinæ 323

18. C. Pascheff, M.D. (Sofia, Bulgaria), Papilloma Limbi Conjunctivæ (Illustrated) 370

19. George Coats (Curator), A Case of Tubercle of the Nerve Head (Illustrated) 381

Part IV.

20. E. Nettleship, Additional Cases of Hereditary Cataract (Illustrated) 389

21. E. Nettleship, Extensive Congenital Opacity of Retina in Yellow-Spot Region of Both Eyes. ? Opaque Nerve-Fibres. High Myopia also probably Congenital. Case under Notice 15 Years (Illustrated) 410

22. J. Herbert Parsons, Ehrlich's Theory of Immunity in its Relationship to Ophthalmology 415

23. C. H. Usher and Henry Fraser, An Analysis of a Series of Consecutive Conjunctivitis Cases seen in Aberdeen (Illustrated) 434

24. W. Ilbert Hancock, Ring Scotoma (Illustrated) 496

25. George Coats, Further Cases of Thrombosis of the Central Vein (Illustrated) 516

26. M. S. Mayou, On Metastatic Infection of the Eye associated with (*a*) Cerebro-spinal Meningitis; (*b*) Typhoid Fever. (Illustrated) 565

27. Malcolm Langton Hepburn, F.R.C.S., Retina in Glaucoma Cup (Illustrated) 574

Index to Volume XVI 585